

# Optical coherence tomography IDs brain atrophy in MS

July 23 2015

---



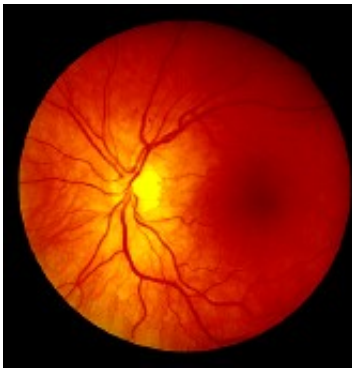

Rates of ganglion cell + inner plexiform layer atrophy mirrors that of whole brain atrophy in multiple sclerosis, as measured by optimal coherence tomography, according to a study published online July 18 in the *Annals of Neurology*.

(HealthDay)—Rates of ganglion cell + inner plexiform layer (GCIP) atrophy mirrors that of whole brain atrophy in multiple sclerosis (MS), as measured by optimal coherence tomography (OCT), according to a study published online July 18 in the *Annals of Neurology*.

In order to validate the utility of OCT as an indicator of neuronal tissue damage in patients with MS, Shiv Saidha, M.B.B.Ch., from Johns Hopkins University in Baltimore, and colleagues examined whether atrophy of specific retinal layers and brain substructures are associated over time. They performed biannual cirrus high definition OCT in 107

patients with MS.

The researchers observed a [correlation](#) between rates of GCIP and whole-brain, gray matter (GM), white matter (WM), and thalamic atrophy. There was a stronger correlation for GCIP and whole-[brain atrophy](#) rates in progressive versus relapsing-remitting MS (RRMS) ( $r = 0.67$ ; P

"Our findings support OCT for clinical monitoring and as an outcome in investigative trials," the authors write.

Several authors disclosed financial ties to the pharmaceutical and biotechnology industries.

**More information:** [Abstract](#)  
[Full Text \(subscription or payment may be required\)](#)

Copyright © 2015 [HealthDay](#). All rights reserved.

Citation: Optical coherence tomography IDs brain atrophy in MS (2015, July 23) retrieved 4 February 2024 from <https://medicalxpress.com/news/2015-07-optical-coherence-tomography-ids-brain.html>

<p>This document is subject to copyright. Apart from any fair dealing for the purpose of private study or research, no part may be reproduced without the written permission. The content is provided for information purposes only.</p>
--